

ISSN: 2639-9229

International Journal of Innovative Surgery

Open Access | Clinical Image

Rectovesical Fistula after EEA Stapler Misfire During Hartmann's Reversal

*Corresponding Author(s): Ilango Sethu

Senior Consultant, Department of GI, HPB and Solid organ Transplant Surgery, MIOT International, 4/112, Mount Poonamallee Rd, Sathya Nagar, Manapakkam, Chennai, Tamil Nadu 600089.

Email: drsilango@gmail.com

Received: Jul 07, 2021 Accepted: Aug 06, 2021

Published Online: Aug 09, 2021

Journal: International Journal of Innovative Surgery

Publisher: MedDocs Publishers LLC

Online edition: http://meddocsonline.org/

Copyright: © Sethu I (2021). This Article is distributed under the terms of Creative Commons Attribution 4.0

International License

Clinical image description

Image shows a retrograde cystogram done in a patient after reversal of a Hartmann's procedure for carcinoma of the rectum. The image shows a fistulous communication between the trigone area of the urinary bladder and the stapled anastomotic site

Patient underwent a second procedure to repair the fistulous site and hand sewn colo-anal anastomosis. He has done well since then.

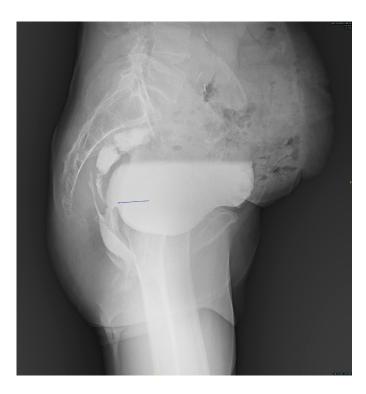



Cite this article: Sethu I. Rectovesical Fistula after EEA Stapler Misfire during Hartmann's Reversal. Int J Innov Surg. 2021; 4(1): 1021.